

Check for updates

#### **REVIEW ARTICLE**

# Neurological complications of interatrial blocks and Bayes' syndrome

Juan M. Farina<sup>1</sup>, Andrés F. Miranda-Arboleda<sup>2,3</sup>, Pablo A. Lomini<sup>4</sup>, and Adrián Baranchuk<sup>2</sup>

<sup>1</sup>Department of Cardiovascular and Thoracic Surgery, Mayo Clinic Arizona, Phoenix, USA; <sup>2</sup>Division of Cardiology, Queen's University, Kingston, Ontario, Canada; <sup>3</sup>Cardiology Department, Pablo Tobón Uribe Hospital, Medellín, Colombia; <sup>4</sup>Medicine Faculty, Universidad de Buenos Aires (UBA), UDH Hospital Dr. Prof. Alejandro Posadas, Buenos Aires, Argentina

# Abstract

Interatrial blocks (IABs) are a variety of abnormalities in the interatrial conduction. Bayes' syndrome is a clinical entity based on the association between advanced IABs and supraventricular tachyarrhythmias, being atrial fibrillation (AF) the most frequent. Due to its negative effects on left atrial electromechanical function, both IABs and Bayes' syndrome are associated with thromboembolic phenomena, causing cardiovascular and neurological complications. In regard to neurological involvement, patients with these conditions have an increased incidence of ischemic events, cognitive impairment, and dementia. These observations triggered the question whether the use of early anticoagulation therapy (before the documentation of AF) could prevent thromboembolic events in patients with IABs diagnosis. This review aims to summarize the most recent evidence describing the association of IABs and Bayes' syndrome with neurological events. Potential early therapeutic options to prevent these undesirable clinical consequences will be also discussed.

Keywords: Interatrial block. Bayes' syndrome. Stroke. Dementia.

# Complicaciones neurológicas en los bloqueos interauriculares y el síndrome de Bayés

#### Resumen

Los bloqueos interauriculares son una variedad de anomalías en la conducción interauricular. El síndrome de Bayes es una entidad clínica basada en la asociación entre bloqueo interauricular avanzado y taquiarritmias supraventriculares, siendo la fibrilación auricular la más frecuente. Debido a sus efectos negativos sobre la función electromecánica de la aurícula izquierda, tanto el bloqueo interauricular como el síndrome de Bayes se asocian a fenómenos tromboembólicos, provocando complicaciones cardiovasculares y neurológicas. En cuanto a la afectación neurológica, los pacientes con estas condiciones tienen una mayor incidencia de eventos isquémicos, deterioro cognitivo y demencia. Estas observaciones generaron la pregunta de si el uso de la terapia de anticoagulación temprana (antes de la documentación de la fibrilación auricular) podría prevenir eventos tromboembólicos en pacientes con diagnóstico de bloqueo interauricular. Esta revisión tiene como objetivo resumir la evidencia más reciente que describe la asociación del bloqueo interauricular y el síndrome de Bayes con eventos neurológicos. También se discutirán posibles opciones terapéuticas tempranas para prevenir estas consecuencias clínicas indeseables.

Palabras clave: Bloqueo interauricular. síndrome de Bayes. Carrera. Demencia.

\*Correspondence:

Adrián Baranchuk E-mail: Adrian.Baranchuk@kingstonhsc.ca Date of reception: 10-03-2022 Date of acceptance: 24-03-2022 DOI: 10.24875/RMN.M22000087 Available online: 08-07-2022 Rev Mex Neuroci. 2022;23(4):157-161 www.revmexneurociencia.com article under the CC RY-NC-ND license

2604-6180 / © 2022 Academia Mexicana de Neurología A.C. Published by Permanyer. This is an open access article under the CC BY-NC-ND license (http://creativecommons.org/licenses/by-nc-nd/4.0/).

# Introduction

Interatrial blocks (IABs) include a variety of disturbances in interatrial conduction and are the most frequent and well-known blocks at the atrial level<sup>1</sup>. IAB is more frequently found in elderly patients (with a prevalence of 8% in septuagenarians) and patients with structural heart disease<sup>2</sup>. These rhythm abnormalities result in varying refractory periods and slower conduction velocities within the atrial myocardium, a potential substrate for the development of atrial arrhythmias.

IABs are classified as (Fig. 1)<sup>1</sup>:

- Partial IAB (first degree): The ECG shows that the P-wave duration is ≥ 120 ms, and usually is bimodal ("notched") in leads I, II, III, and aVF.
- Advanced IAB (third degree): The diagnosis is made when a P-wave duration is ≥ 120 ms, and the morphology of the P-wave in the inferior leads (II, III, and aVF) is biphasic or "positive-negative."
- Intermittent IAB (second degree): IAB may occur transiently on a beat-to-beat basis or associated with changes in heart rate or following pauses induced by premature contractions. The P-wave morphology may show transient morphology changes in the same recording.

Advanced IAB is an increasingly recognized surrogate of atrial dysfunction and a trigger of atrial dysrhythmias, mainly atrial fibrillation (AF)<sup>3</sup>. The combination between IAB and supraventricular arrhythmias is known as Bayes' syndrome<sup>1</sup>.

Recent studies have demonstrated a strong relationship between IAB or Bayes' syndrome and thromboembolic phenomena, with cardiovascular and neurological consequences. Regarding neurological involvement, patients with IAB or Bayes' syndrome have an increased incidence of ischemic events, cognitive impairment, and dementia<sup>4-6</sup>. These observations triggered the hypothesis that the early use of anticoagulation and antiarrhythmic therapy could have benefits in patients with IAB before the documentation of AF<sup>7</sup>.

This review aims to summarize the most recent evidence describing the association of IAB (and Bayes' syndrome) with neurological events, focusing on stroke, dementia, and cognitive impairment. Potential early therapeutic options to prevent these undesirable clinical consequences will also be discussed. mainly related to the potential development of supraventricular arrhythmias and impaired left atrium contractility<sup>7</sup>.

Advanced IAB was shown to be a significant predictor of both new-onset and recurrent AF<sup>3</sup>. As is known, AF is one of the most frequent causes of stroke and can be detected in nearly 25% of all patients with stroke by sequentially combining different electrocardiographic methods<sup>8</sup>. The rationale for the association between IAB and AF is probably related with atrial remodeling and fibrosis seen in both conditions; in IAB the delayed left atrium activation produces an abnormal contraction against a closed mitral valve, increasing left atrium pressure. This leads to progressive dilation, more fibrosis, an increase in pro-inflammatory markers and favors the occurrence of AF<sup>4</sup>.

Furthermore, IAB has shown to be a predictor of embolic stroke even when there is no documentation of AF<sup>9</sup>. In a big-scale study, the incidence of ischemic stroke was more than two-fold in patients with advanced IAB as compared to those without, even after the adjustment for traditional risk factors and symptomatic AF<sup>10</sup>. Similar investigations found a significantly high frequency (between 61 and 80%) of IAB in patients with sinus rhythm and a history of stroke<sup>11,12</sup>. This link between stroke and IAB in the absence of documented AF (or other atrial arrhythmias) can be explained by the specific electromechanical disorders in this condition. In advanced IAB, depolarization follows a caudo-cranial route, first toward the AV node and then in a retrograde direction through the left atrium resulting in poor left atrial electromechanical function<sup>13</sup>. This impaired functioning of the left atrium can predispose to clot formation and embolic phenomena, even in the absence of other atrial arrhythmias.

The association between advanced IAB and stroke has been demonstrated in different settings and conditions, including the general population, very elderly patients, and patients with high CHADS2 score<sup>4,14</sup>. Also in patients with a history of an embolic stroke of unknown source, advanced IAB predicted the recurrence of a cerebrovascular event<sup>15</sup>.

The detection of IAB should be considered in the risk stratification of patients in sinus rhythm that are at high risk of stroke, even if they have no documented AF. In addition, in patients that present with ischemic stroke and IAB is present in the ECG, the search for AF must be intensified<sup>9</sup>.

#### IABs and stroke

Cardiac embolism is a common cause of ischemic stroke. Pathophysiological mechanisms that can explain the link between IABs and stroke are multiple and are

# IABs and silent cerebrovascular disease

Clinical implications of silent cerebrovascular disease include an increased risk for future symptomatic ischemic stroke, memory impairment, and cognitive

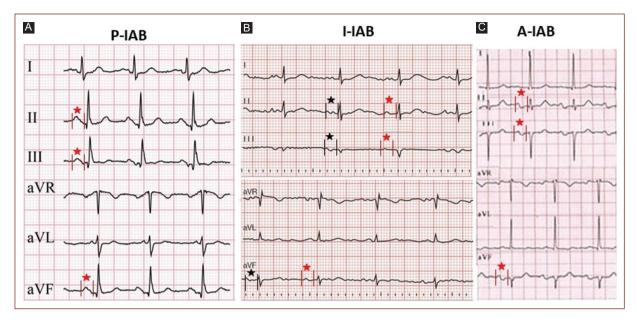

**Figure 1.** Classification of typical atrial block. **A:** partial interatrial block (first degree): P wave duration >120 ms but there is no typical biphasic morphology in II, III, and aVF (red star). **B:** intermittent interatrial block (second degree): Note how the P wave switches from type II atypical IAB by morphological criteria (black stars), given by biphasic P waves in III and aVF, to a normal intermittent atrial conduction with the disappearance of the negative component in II, III, and aVF (red star). **C:** advanced atrial block (third degree): P wave >120 ms with a biphasic component in II, III, and aVF (red star).

decline. At least two publications reported the association between IAB and silent brain infarctions.

In a case–control study, IAB was significantly associated with the incidence of asymptomatic cerebrovascular disease using Magnetic Resonance Imaging (MRI) examination. IAB was present in 59% of the patients with silent brain ischemia. Older age, uncontrolled hypertension, and higher CHA2DS2-VASc were significantly more common in patients with silent vascular disease<sup>16</sup>.

A cross-sectional study observed an association between advanced IAB and the total burden of asymptomatic cerebral small vessel disease in 499 patients with no documented AF. This association was independent of left atrium diameters, left ventricle ejection fraction, left ventricle wall thickness, and other possible confounding factors. Interestingly, this study constructed a small vessels disease score to better represent the burden of cerebral damage, instead of a single MRI manifestation<sup>17</sup>.

Screening for IAB might help to improve risk stratification of individuals at an elevated risk of subclinical cerebrovascular diseases.

# IABs and cognitive impairment

The association of AF with cognitive impairment and dementia has been previously described<sup>18</sup>. In patients

in sinus rhythm with IAB and in those with Bayes' syndrome the association seems to be very similar. In fact, recently published data confirm the association of P-wave duration with cognitive impairment and dementia<sup>19</sup>. Pathophysiological mechanisms that explain these associations are probably multifactorial and include symptomatic ischemic stroke and silent cerebral infarcts, but also hemorrhages and hypoperfusion due to hemodynamic alterations that lead to reduced cardiac output and decreased diastolic cerebral arterial flow<sup>4,20</sup>.

In the prospective BAYES registry, which included patients aged 70 years and older with structural heart disease in sinus rhythm, an association (independent of age, sex, and other confounding factors) between IAB and cognitive impairment was found<sup>5</sup>. Interestingly, the relationship between IAB and cognitive impairment was also present during follow-up and was independent of AF and the history of stroke.

The Advanced Characterization of Cognitive Impairment in Elderly with IABs (CAMBIAD study) was a case-control multicenter study conducted in 265 subjects aged 70 years and older in sinus rhythm without significant structural heart disease. This study included 143 cases with mild cognitive impairment (Mini-Mental State Examination score 20-25) and 122 controls with normal cognitive

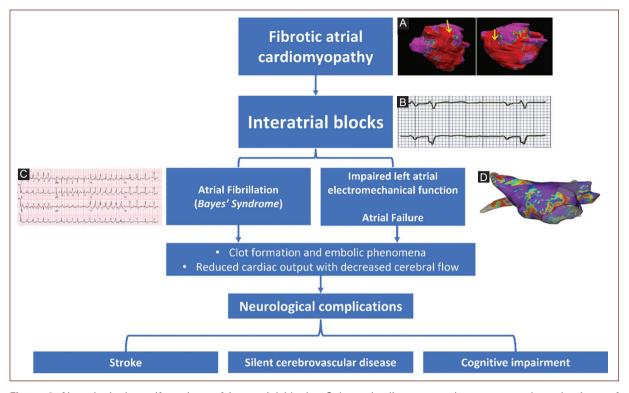

**Figure 2.** Neurological manifestations of interatrial blocks. Schematic diagram on the causes and mechanisms of neurological manifestations in interatrial blocks. **A**: three-dimensional reconstruction of a cardiovascular magnetic resonance showing extensive biatrial fibrosis. The image depicts the degree of fibrosis in a color scale (dense fibrosis in red). **B**: advanced interatrial block. Note the characteristics of the P wave, with a duration >120 ms and a biphasic component. **C**: atrial fibrillation as one of the finals manifestations of electrical and anatomical abnormalities in the left atrium. **D**: evidence of atrial fibrosis in a bipolar three-dimensional mapping of the left atrium. Purple color represents normal tissue colored areas (yellow, green, blue, and red) correspond to low-voltage fibrotic tissue.

function. Patients with cognitive impairment had longer P-wave duration, higher prevalence of IAB, and higher prevalence of advanced IAB when compared to controls. IAB was independently associated with mild cognitive impairment, both for partial and advanced IAB but with a stronger association in the case of advanced IAB<sup>21</sup>.

An association with dementia has also been suggested, particularly in patients with advanced IAB<sup>2</sup>. In the Cardiac and Clinical Characterization of Centenarians study, the prevalence of dementia progressively increased when passing from normal P-wave, to partial IAB, advanced IAB, and AF. Therefore, a systematic assessment of the cognitive status at baseline and during follow-up in patients with advanced IAB or Bayes' syndrome should be considered<sup>2</sup>.

#### Role of early therapeutic interventions

The rationale of considering anticoagulation in patients with IAB and no documentation of AF relies on several observations. First, some studies using implantable devices have demonstrated a lack of a clear temporal relationship between cryptogenic stroke and paroxysmal AF, supporting the hypothesis of the importance of a prothrombogenic state in the left atrium, even in the absence of AF<sup>22</sup>. Furthermore, advanced IAB and AF share multiple clinical and pathophysiological similarities; both processes present the same anatomical substrate (fibrotic atrial cardiomyopathy) (Fig. 2), which can induce blood stasis, hypercoagulation, and more atrial fibrosis<sup>7,23,24</sup>. Finally, IABs have demonstrated to be a risk factor for stroke and cerebrovascular diseases even in the absence of AF<sup>9-12</sup>.

There are ongoing studies aiming to compare the efficacy of anticoagulation in patients with advanced IAB with no prior documentation of AF. The results of these studies will allow determining the efficacy of this early therapeutic intervention in patients with advanced IAB and no demonstrated AF. If positive results are found, a global strategy for anticoagulation to prevent References stroke in patients without AF should be considered.

Regarding antiarrhythmic treatment in IAB with no AF documentation the current situation is similar. Considering the clear and strong association of IAB with atrial arrhythmias, the idea of considering antiarrhythmic treatment when IABs are detected seems reasonable. Indeed, this idea was suggested in a small series, and anti-arrhythmic treatment of patients with advanced IAB has shown to reduce AF occurrence<sup>13,25</sup>. However, no randomized data are available at present times and whether antiarrhythmic treatment should be used to prevent arrhythmias in asymptomatic patients with IAB needs still to be tested in large prospective trials.

# Conclusion

The presence of IABs is strongly associated with negative neurological consequences, mainly as a result of cardioembolic events. These conduction abnormalities need to be included in the diagnosis work-up when there is no clear cause for neurological symptoms. The use of early anticoagulation and antiarrhythmic treatment to prevent these undesirable consequences needs to be further evaluated in large trials.

# **Conflicts of interest**

None.

# Funding

None.

# Ethical disclosures

Protection of human and animal subjects. The authors declare that the procedures followed were in accordance with the regulations of the Relevant Clinical Research Ethics Committee and with those of the Code of Ethics of the World Medical Association (Declaration of Helsinki).

Confidentiality of data. The authors declare that they have followed the protocols of their work center on the publication of patient data.

Right to privacy and informed consent. The authors have obtained approval from the Ethics Committee for analysis and publication of routinely acquired clinical data and informed consent was not required for this retrospective and observational study.

- 1. Bayés de Luna A, Baranchuk A, Alberto Escobar Robledo L, van Roessel AM, Martínez-Sellés M. Diagnosis of interatrial block. J Geriatr Cardiol. 2017;14:161-5.
- 2. Martínez-Sellés M, Massó-van Roessel A, Álvarez-García J, de la Villa BG, Cruz-Jentoft AJ, Vidán MT, et al. Interatrial block and atrial arrhythmias in centenarians: prevalence, associations, and clinical implications. Heart Rhvthm. 2016:13:645-51.
- 3. Tse G, Wong CW, Gong M, Wong WT, Bazoukis G, Wong SH, et al. Predictive value of inter-atrial block for new onset or recurrent atrial fibrillation: a systematic review and meta-analysis. Int J Cardiol. 2018;250:152-6.
- 4. Martínez-Sellés M, Elosua R, Ibarrola M, de Andrés M, Díez-Villanueva P, Bavés-Genis A. et al. Advanced interatrial block and P-wave duration are associated with atrial fibrillation and stroke in older adults with heart disease: the BAYES registry. Europace. 2020;22:1001-8.
- 5. Martínez-Sellés M. Martínez-Larrú ME. Ibarrola M. Santos A. Díez-Villanueva P. Bavés-Genis A. et al. Interatrial block and cognitive impairment in the BAYES prospective registry. Int J Cardiol. 2020;321:95-8.
- 6. Iomini P, Martínez-Sellés M, Elosua R, Bayés-de-Luna A, Baranchuk A. Síndrome de Bayés, accidente cerebrovascular y demencia. Arch Peru Cardiol Cir Cardiovasc, 2021;2:213-23.
- 7. Baranchuk A, Alexander B, Cinier G, Martinez-Selles M, Tekkesin AI. Elousa R, et al. Bayés's syndrome: time to consider early anticoagulation? North Clin Istanb. 2018;5:370-8.
- 8. Sposato LA, Cipriano LE, Saposnik G, Vargas ER, Riccio PM, Hachinski V, et al. Diagnosis of atrial fibrillation after stroke and transient ischaemic attack: a systematic review and meta-analysis. Lancet Neurol. 2015;14:377-87.
- 9. Bayés de Luna A, Martínez-Sellés M, Bayés-Genís A, Elosua R, Baranchuk A. Surface ECG interatrial block-guided treatment for stroke prevention: rationale for an attractive hypothesis. BMC Cardiovasc Disord. 2017;17:211.
- 10. O'Neal W, Kamel H, Zhang ZM, Chen LY, Alonso A, Soliman EZ, et al. Advanced interatrial block and ischemic stroke: the atherosclerosis risk in communities study. Neurology. 2016;87:352-6.
- 11. Ariyarajah V, Puri P, Apiyasawat S, Spodick DH. Interatrial block: a novel risk factor for embolic stroke? Ann Noninvasive Electrocardiol. 2007;12:15-20.
- 12. Lorbar M, Levrault R, Phadke JG, Spodick DH. Interatrial block as a predictor of embolic stroke. Am J Cardiol. 2005;95:667-8.
- 13. Chhabra L, Devadoss R, Chaubey VK, Spodick DH. Interatrial block in the modern era. Curr Cardiol Rev 2014;10:181-9.
- 14. Wu JT, Wang SL, Chu YJ, Long DY, Dong JZ, Fan XW, et al. CHADS2 and CHA2DS2-VASc scores predict the risk of ischemic stroke outcome in patients with interatrial block without atrial fibrillation. J Atheroscler Thromb. 2017;24:176-84.
- 15. Carrillo-Loza K, Baranchuk A, Serrano F, Hasseb S, Espinosa Lira F, Soriano E, et al. Advanced interatrial block predicts recurrence of embolic stroke of undetermined source. Neurologia (Engl Ed). 2021 Oct 13:S2173-5808(21)00162-0. doi: 10.1016/j.nrleng.2019.10.008. Epub ahead of print. PMID: 34656503.
- 16. Çinier G, Tekkeşin Aİ, Çelik TY, Mercan O, Tanboğa HI, Günay MB, et al. Value of interatrial block for the prediction of silent ischemic brain lesions. J Atr Fibrillation. 2018;11:2037
- 17. Wang Z, Qin H, Chen G, Mok VC, Dai Y, Cai Y, et al. Association between advanced interatrial block and small vessel diseases in the brain. Quant Imaging Med Surg. 2020;10:585-91.
- 18. Diener HC, Hart RG, Koudstaal PJ, Lane DA, Lip GY. Atrial fibrillation and cognitive function: JACC review topic of the week. J Am Coll Cardiol. 2019;73:612-9.
- 19. Gutierrez A, Norby FL, Maheshwari A, Rooney MR, Gottesman RF, Mosley TH, et al. Association of abnormal P-wave indices with dementia and cognitive decline over 25 years: ARIC-NCS (the atherosclerosis risk in communities neurocognitive study). J Am Heart Assoc. 2019;8:e014553.
- 20. Conen D, Rodondi N, Müller A, Beer JH, Ammann P, Moschovitis G, et al. Relationships of overt and silent brain lesions with cognitive function in patients with atrial fibrillation. J Am Coll Cardiol. 2019;73:989-99.
- 21. Herrera C, Bruña V, Abizanda P, Díez-Villanueva P, Formiga F, Torres R, et al. Relation of interatrial block to cognitive impairment in patients ≥70 years of age (from the CAMBIAD case-control study). Am J Cardiol. 2020;136:94-9.
- 22. Martin DT, Bersohn MM, Waldo AL, Wathen MS, Choucair WK, Lip GY, et al. IMPACT Investigators. Randomized trial of atrial arrhythmia monitoring to guide anticoagulation in patients with implanted defibrillator and cardiac resynchronization devices. Eur Heart J. 2015;36:1660-8.
- 23. Benito EM, De Luna AB, Baranchuk A, Mont L. Extensive atrial fibrosis assessed by late gadolinium enhancement cardiovascular magnetic resonance associated with advanced interatrial block electrocardiogram pattern. Europace. 2017;19:377.
- 24. Bisbal F, Baranchuk A, Braunwald E, de Luna AB, Bayés-Genís A. Atrial failure as a clinical entity: JACC review topic of the week. J Am Coll Cardiol. 2020:75:222-32.
- 25. Baranchuk A, Villuendas R, Bayes-Genis A, Goldwasser D, Chiale P, de Luna AB, et al. Advanced interatrial block: a well-defined electrocardiographic pattern with clinical arrhythmological implications. Europace. 2013;15:1822.