

[dx.doi.org/10.17488/RMIB.39.1.10](https://doi.org/10.17488/RMIB.39.1.10)

A fuzzy approach for feature extraction of brain tissues in Non-Contrast CT

Un enfoque difuso para la extracción de características de tejidos cerebrales en TC no contrastada

N. Gordillo-Castillo¹, A. Davis-Ortiz², F. X. Aymerich², J. Mejía-Muñoz¹, J. García-Quintero¹, M. López-Córdova³, S. Andrade-Luján³

¹Universidad Autónoma de Ciudad Juárez, México

²Universidad Politécnica de Cataluña, España

³Colegio de Especialistas en Radiología e Imagen de Ciudad Juárez, México

ABSTRACT

In neuroimaging, brain tissue segmentation is a fundamental part of the techniques that seek to automate the detection of pathologies, the quantification of tissues or the evaluation of the progress of a treatment. Because of its wide availability, lower cost than other imaging techniques, fast execution and proven efficacy, Non-contrast Cerebral Computerized Tomography (NCCT) is the most used technique in emergency room for neuroradiology examination, however, most research on brain segmentation focuses on MRI due to the inherent difficulty of brain tissue segmentation in NCCT. In this work, three brain tissues were characterized: white matter, gray matter and cerebrospinal fluid in NCCT images. Feature extraction of these structures was made based on the radiological attenuation index denoted by the Hounsfield Units using fuzzy logic techniques. We evaluated the classification of each tissue in NCCT images and quantified the feature extraction technique in images from real tissues with a sensitivity of 92% and a specificity of 96% for images from cases with slice thickness of 1 mm, and 96% and 98% respectively for those of 1.5 mm, demonstrating the ability of the method as feature extractor of brain tissues.

KEYWORDS: Brain tissue segmentation, NCCT, fuzzy logic

RESUMEN

En neuroimagen, la segmentación de tejidos cerebrales es una parte fundamental de las técnicas que buscan automatizar la detección de patologías, la cuantificación de tejidos o la evaluación del progreso de un tratamiento. Debido a su amplia disponibilidad, menor costo que otras técnicas de imagen, rápida ejecución y eficacia probada, la tomografía computarizada cerebral sin contraste (TCNC) es la técnica mayormente utilizada en emergencias para el examen neurorradiológico, sin embargo, la dificultad inherente que representa la segmentación de los tejidos cerebrales, hace que la mayoría de las investigaciones sobre la segmentación del cerebro se centren en la resonancia magnética. En este trabajo se realizó la caracterización de tres tejidos cerebrales: sustancia blanca, sustancia gris y líquido cefalorraquídeo en imágenes TCNC. Dichas estructuras fueron caracterizadas con base en el índice de atenuación radiológica denotadas por las Unidades Hounsfield utilizando técnicas de lógica difusa. Se evaluó la caracterización de cada tejido en diversos cortes de TCNC y se cuantificó la técnica de extracción de características en imágenes a partir de tejidos reales con una sensibilidad de 92% y una especificidad de 96% para tejidos en cortes de 1 mm de grosor y 96% y 98% para los de 1.5 mm demostrando la habilidad del método como extractor de características de los tejidos cerebrales.

PALABRAS CLAVE: Segmentación de tejidos cerebrales, TCNC, lógica difusa

Correspondencia

DESTINATARIO: **Nelly Gordillo Castillo**

INSTITUCIÓN: **Universidad Autónoma de Ciudad Juárez**

DIRECCIÓN: **Av. Plutarco Elías Calles #1210, Col. Fovissste Chamizal, C. P. 32310, Ciudad Juárez, Chihuahua, México**

CORREO ELECTRÓNICO: **nelly.gordillo@uacj.mx**

Fecha de recepción:

8 de septiembre de 2017

Fecha de aceptación:

29 de diciembre de 2017

INTRODUCTION

Computed Tomography (CT) and Magnetic Resonance Imaging (MRI) are the mainstays of neuroimaging. Even with its main drawbacks: ionizing radiation and limited soft tissue contrast compared to MRI, cranial CT remains an often utilized modality in the emergency room because of its wide availability (average of 24 for CT in OECD countries vs 14 for MRI ^[1]), quick results, and accuracy in detecting intracranial hemorrhage, middle ear/temporal bone pathology, bone lesions, and fractures of the spine or skull ^[2]. Several contributions have been made to pattern recognition techniques and medical image analysis, in order to develop and implement automatic tools that can improve the efficiency of pathology detection based on the segmentation of anatomical structures ^{[3][4]}. In neuroimaging, brain tissue segmentation (BTS) plays a key role in the study of various abnormalities, brain development and evaluation of the progress of treatment ^[5]. BTS is important for subsequent applications such as tissue dependent perfusion analysis and automated detection and quantification of cerebral pathology ^[6]. Cerebrospinal fluid (CSF), white matter (WM) and gray matter (GM) are the basic tissue types in BTS. Subsections of the image with specific characteristics are labeled with the aim of achieving homogeneous partitions representing CSF, WM and GM. Because it provides superior contrast of soft tissue structures, MRI is the method of choice for imaging the brain and most research on brain segmentation focuses on MRI ^[7]. In CT the research is mostly limited to the segmentation of the pathology, without segmenting the brain tissues separately ^{[6][8]}. In order to segment and obtain an estimate of total intracranial volume, in ^[9] was proposed an algorithm that combines morphological operations, intensity thresholding and mixture modelling from CT and MRI. The model in CT was limited to the quantification of two classes: tissue (brain tissue and CSF) and bone, whereas in MRI the classes of WM and GM were quantified separately. Inspired by sparsity constrained classification, in ^[10] was proposed

a dictionary learning framework for image segmentation. Experiments performed on infant CT brain images accurately segmented three classes: CSF, brain and subdural hematoma collections. Berndt et al. ^[11] evaluated the ability of single and dual energy computed tomography (SECT, DECT) to estimate tissue composition and density for usage in Monte Carlo simulations of irradiation induced β^+ activity distributions. A DECT-based brain tissue segmentation method was developed for WM, GM and CSF. The elemental composition of reference tissues was assigned to closest CT numbers in DECT space. Unfortunately, in comparison to MR brain segmentation, Dice similarity coefficients for WM, GM and CSF were 0.61, 0.67 and 0.66.

The inherent difficulty in extracting relevant and non-redundant features, segmenting and quantifying brain tissues, has increased the use of soft computing techniques in brain tissue segmentation. Fuzzy logic has the potential to combine human heuristics in computer-aided decision making, it opens the door to construction of better models of reality and involves exploitation of a tolerance for imprecision ^[12]. Fuzzy logic has been applied in all disciplines of medicine in some form of classification, detection, segmentation and control ^{[13][14][15]}, and recently its applicability in neurosciences, especially in brain tissue segmentation, is also increasing ^{[16][17][18]}.

In this paper, a fuzzy approach is presented for brain tissues (CSF, WM and GM) feature extraction in Non-Contrast Computed Tomography. The structures were characterized based on the radiological attenuation index denoted by the Hounsfield Units.

MATERIAL AND METHODS

The methodology is composed of three main elements: pre-processing, feature extraction and validation of features. The data used in this study were obtained from the College of Radiology and Imaging Specialists of Ciudad Juárez. We used NCCT brain

imaging, 120 cases of non-pathological patients (male and female) with thicknesses of 1 mm (74 cases) and 1.5 mm (46 cases) and mean ages of 30 ± 20 years. Image datasets have a resolution of 512×512 pixels (16-bits). The cases were collected from 3 CT scanners, from two hospitals located in Cd. Juárez, México. Their use in this research was approved by a bioethics committee. We used 40 cases for the training dataset and the rest for the test dataset.

Pre-processing

In this first stage of the methodology it was necessary to perform the standardization of the images through two steps: the gray scale conversion to Hounsfield Units, and a skull stripping algorithm to delimit the region of interest. We identified and discarded all cases containing CT artifacts: noise, beam hardening, scatter, pseudoenhancement, motion, cone beam, helical, ring, and metal artifacts [19].

Conversion to Hounsfield Units

A Hounsfield Unit is the number assigned to each pixel in the CT image and is the expression of the density of the irradiated object. It represents the absorption characteristics or the linear attenuation coefficient of a particular volume of tissue. The HU scale has a range from -1000 to +1000, each constituting a different level of optical density. This scale of relative densities is based on air (-1000), water (0) and dense bone (+1000). The CT cases from DICOM files are in gray levels, therefore they were converted to HU following next equation:

$$HU(i, j) = m * Y(i, j) + a \quad (1)$$

where Y is the gray level, m is the rescale slope and a is the rescale intercept, these two data can be found in the information contained in the DICOM file.

Skull stripping

Skull stripping (SS) aims to segment the brain tissue from the skull and non-brain intracranial tissues. It is

an important pre-processing step in neuroimaging analysis before other processing algorithms can be applied [20]. We implemented the SS algorithm proposed in [21]. The main features of this skull stripping algorithm are the simplicity and robustness. It is simple since neither pre-processing of the image data nor contour refinement is required. This algorithm creates an image mask of the brain that limits processing to only those pixels contained by the mask. The SS algorithm is divided into four steps: binarization, morphological closing, subtraction to eliminate the skull and area labelling.

Binarization: once the window setting is performed defining the upper and lower tissue densities (u_d and l_d respectively, values for display on brain CT: center 35, window width 70, the original image O_{im} is binarized (B_{im}) as:

$$B_{im}(i, j) = \begin{cases} 1 & \text{if } O_{im}(i, j) \geq l_d \\ 0 & \text{if } O_{im}(i, j) < l_d \end{cases} \quad (2)$$

Morphological closing: a morphological closing (Eq. 3) was performed to eliminate small holes, filling and connecting them to near components. A disk shaped structural element (se) was used:

$$C_{im} = B_{im} \cdot se = (B_{im} \oplus se) \ominus se \quad (3)$$

Subtraction to eliminate the skull: a new image (S_{im}) is obtained subtracting the closed image from the original image in order to separate the brain tissue from the rest of the image.

$$S_{im}(i, j) = \begin{cases} s & \text{if } s \geq l_d \\ 0 & \text{otherwise} \end{cases} \quad (4)$$

Area labeling: neighborhoods of contiguous pixels are labeled in order to define the encephalon as the largest area (A) found in the image. The mask M_{im} contains the intracranial region data where the background and skull are discarded.

$$M_{im}(i,j) = \begin{cases} O_{im}(i,j) & \text{if } (i,j) \in A \\ 0 & \text{otherwise} \end{cases}. \quad (5)$$

Feature extraction

At this stage, under the guidance of two expert neuroradiologists, subsets of brain tissue (CSF, WM and GM) were selected with the aim of analyzing their HU characteristics. The subsets were mainly obtained for white matter, from the region of the knee of the corpus callosum and semioval centers; for gray matter, of the head and body of the caudate nucleus; and the ventricles for cerebrospinal fluid. The training set was composed of 1920 tissue samples: 4 samples (sub images of at least 10 x 10 pixels) of each tissue using 4 slices (per case) of the 40 cases.

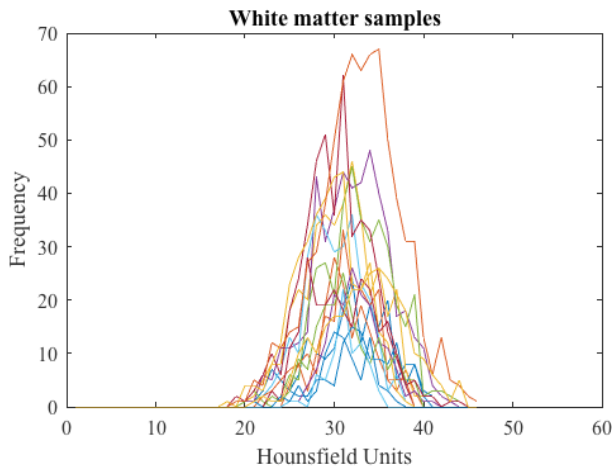

FIGURE 1. Histograms of 20 white matter tissue samples.

TABLE 1. Main statistical measurements in Hounsfield Units of NCCT brain tissues for different slice thickness ('th' in mm).

Tissue	th	min	max	mean	var
CSF	1	0	14	6.4	11.7
	1.5	0	14	6.1	8.6
WM	1	17	46	29.4	18.8
	1.5	20	36	29.9	7.1
GM	1	28	64	46.4	35.7
	1.5	31	59	44.5	17.9

Histogram analysis

After the tissue samples were selected we obtained their corresponding histogram (Fig. 1) and analyzed its HU characteristics (Table 1).

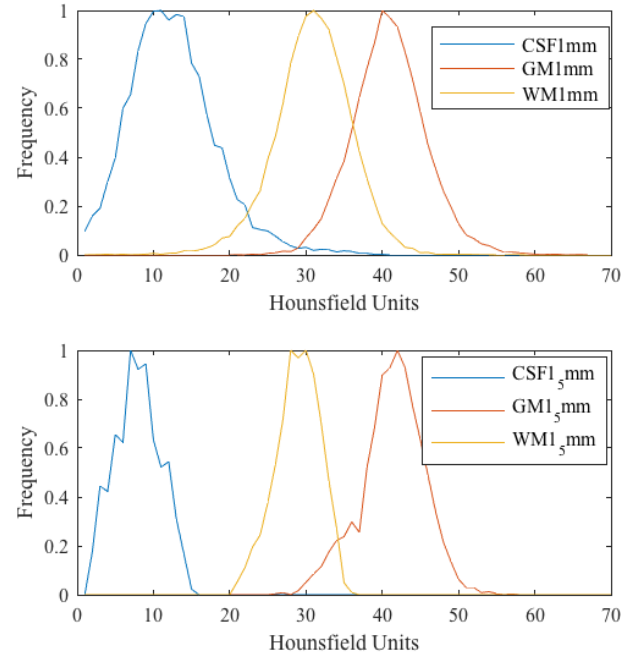

FIGURE 2. Normalized histograms of 1 mm (top) and 1.5 mm (bottom) CSF, WM and GM.

We arranged the frequencies of the tissue samples into three vectors and obtained their corresponding histograms (Fig. 2). The cerebrospinal fluid presents the lowest values in HU followed by those of the white matter, and the gray matter with the highest values. The histograms of gray and white matter overlap in their distributions, the overlap becomes greater as the slice thickness is thinner.

Fuzzy Membership Functions

The basic element in fuzzy systems is the membership function (mf). For this study was necessary to define an appropriate set of mfs that could be correctly adapted to NCCT data, and consequently to efficiently separate WM and GM tissues. A fuzzy set A is defined using a membership function for the elements of a universe of discourse U with elements in the $[0,1]$

interval. The closer $A(u)$ is to 1 the higher would be the membership of object u to set A . Membership functions are generally denoted by μ , being the most common the triangular and trapezoidal.

We selected the membership function based on the cumulative distribution function ^[22] due to its proven classification efficiency in histograms with varying degrees of asymmetry and overlapping. The mathematical description is as follows:

$$\mu_C(p_{ij}) = \min \left\{ 1, \frac{cdf_L(p_{ij})}{a_1}, \frac{cdf_R(p_{ij})}{a_2} \right\} \quad (6)$$

C is the characteristic to be assessed in a population. $cdf_L(p_{ij})$ and $cdf_R(p_{ij})$ are the values of the left and right cumulative distribution functions associated to pixel p_{ij} for the characteristic C . a_1 and a_2 are parameters in the (0,1) interval that must be adjusted according to the overlap between the populations to be evaluated, increasing their value proportionally to the overlapping degree. Using Eq. (6), a membership function associated to each of the histograms of CSF, WM and GM, μ_{CSF} , μ_{WM} and μ_{GM} , was implemented (Fig. 3).

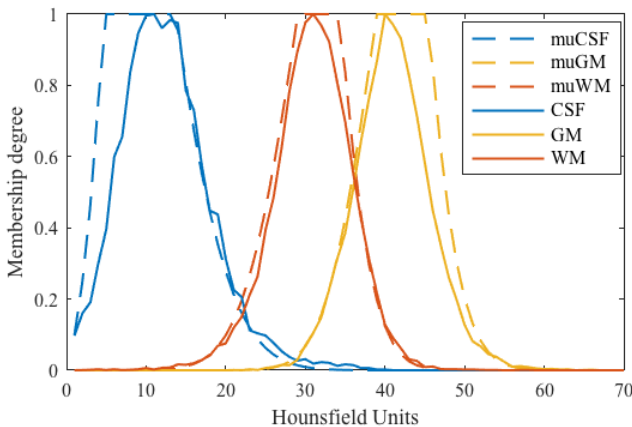

FIGURE 3. Histograms of CSF, WM and GM and their corresponding membership functions.

A pixel p_{ij} is CSF if Eq. (7) is fulfilled, is WM if (8), and GM if (9).

$$\mu_{CSF}(p_{ij}) > \mu_{WM}(p_{ij}) \text{ and } \mu_{CSF}(p_{ij}) > \mu_{GM}(p_{ij}) \quad (7)$$

$$\mu_{GM}(p_{ij}) > \mu_{CSF}(p_{ij}) \text{ and } \mu_{GM}(p_{ij}) > \mu_{WM}(p_{ij}) \quad (8)$$

$$\mu_{WM}(p_{ij}) > \mu_{CSF}(p_{ij}) \text{ and } \mu_{WM}(p_{ij}) > \mu_{GM}(p_{ij}) \quad (9)$$

Validation of features

The extracted features were validated by means of a quantitative classification, for this, several images were generated (Fig. 4) from real tissues extracted from cases that did not belong to the training set. The images contained at least 100 pixels of CSF, WM and GM tissue. Subsequently, real images were classified in order to qualitatively analyze the characterization of each tissue.

FIGURE 4. Sample image from real tissues. It contains two samples of GM tissue and one sample of CSF and WM.

RESULTS AND DISCUSSION

The conditions of equations 8, 9 and 10 were evaluated in the synthetic images. For each input image, an output image was obtained where black was used to represent CSF, gray for GM and white for WM. Figure 5 shows three examples of synthetic images from real tissues and their corresponding classification. A misclassification can be observed as a pixel of a different color to the one assigned to that tissue, for example in Fig. 5, the black pixel observed in the WM tissue (white) in output image 1 indicates that one WM pixel was misclassified as CSF (black).

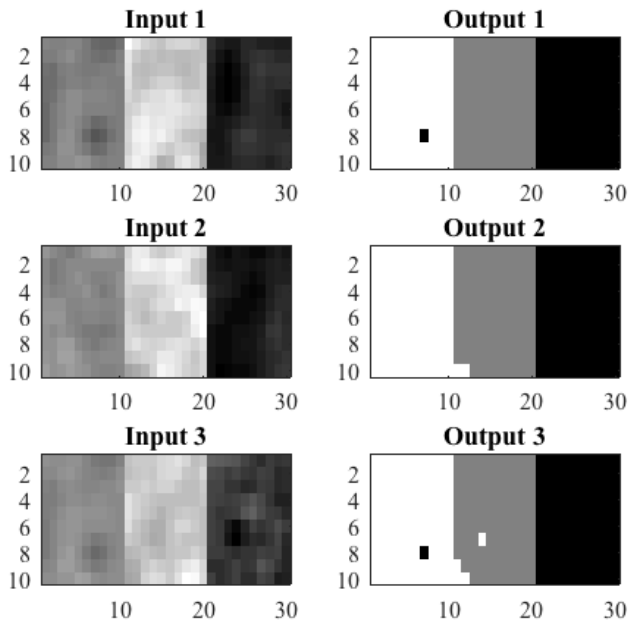

FIGURE 5. Examples of synthetic images from real tissues: white matter, grey matter and cerebrospinal fluid, and their corresponding classification.

TABLE 2. Error matrix of the classification of brain tissues for synthetic images from cases with slice thickness of 1 mm.

	CSF	WM	GM	Total
CSF	9531	468	1	10000
WM	272	8891	837	10000
GM	2	1075	8923	10000
Total	9805	10434	9761	30000
Overall Accuracy				91%

TABLE 3. True positive and negative rates of the classification of brain tissues for synthetic images from cases with slice thickness of 1 mm.

	TP	TN	FP	FN	TPR	SPC
CSF	10000	20000	274	469	96%	99%
WM	10000	20000	1543	1109	90%	93%
GM	10000	20000	838	1077	90%	96%
					92%	96%

Table 2 and Table 3 show the confusion or error matrix and the results of the true positive rate (TPR) or sensitivity and the true negative rate or specificity (SPC) for the images from cases with slice thickness of 1 mm.

TABLE 4. Error matrix of the classification of brain tissues for synthetic images from cases with slice thickness of 1.5 mm.

	CSF	WM	GM	Total
CSF	2384	16	0	2400
WM	0	2449	351	2800
GM	0	28	2772	2800
Total	2384	2493	3123	8000
Overall Accuracy				95%

TABLE 5. True positive and negative rates of the classification of brain tissues for synthetic images from cases with slice thickness of 1.5 mm.

	TP	TN	FP	FN	TPR	SPC
CSF	2400	5600	0	16	99%	100%
WM	2800	5200	44	351	89%	99%
GM	2800	5200	351	28	99%	94%
					96%	98%

The same is shown in Table 4 and Table 5 for slices of 1.5 mm.

In both cases, those of 1 mm and 1.5 mm, some misclassifications were presented in the HU in which WM overlaps with GM. However, considering the overlap that exists between WM and GM tissues, the TPR and SPC values of the three tissues, as well as the overall accuracy demonstrate a correct feature extraction and consequent outstanding classification. These results can be appreciated in the images of Fig. 6, where the 3 tissues are clearly distinguished.

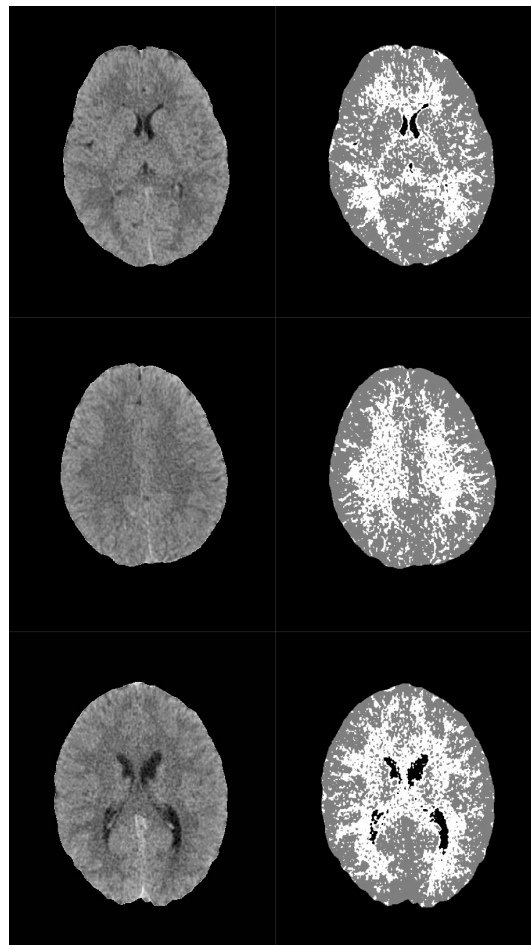

FIGURE 6. Results of the classification of the three tissues in NCCT images: CSF in black, WM in white, and GM in gray.

CONCLUSIONS

The correct feature extraction of brain tissues: cerebrospinal fluid, white matter and gray matter in non-pathological cases of NCCT, was achieved in slice thickness of 1 mm and 1.5 mm. The benefits of the membership function based on the cumulative distribution function allowed the correct separation and quantification of the three tissues, which until now

had not been reported in the literature. The membership function correctly adapts to the non-symmetrical and overlapping distributions of the brain tissues, reinforcing the idea of continuing to work with fuzzy logic techniques. It is also necessary to extend this work using segmentation techniques that reduce misclassifications, and adapt this model for its use in the quantification of brain tissue volumes.

REFERENCES

- [1] OECD. Health at a Glance 2017 . OECD Publishing; 2017. http://dx.doi.org/10.1787/health_glance-2017-en
- [2] Benseler JS. Neuroimaging. In: The Radiology Handbook: A Pocket Guide to Medical Imaging. Athens, Ohio: Ohio University Press; 2006. p. 176-93.
- [3] Hernández Juárez S, Mejía Rodríguez AR, Arce Santana ER. Dinámica Pulmonar de Estructuras Anatómicas de Interés en Imágenes 4DCT. Rev Mex Ing Biomédica; Vol 38 Núm 1 Enero - Abril . 2017; <https://doi.org/10.17488/RMIB.38.1.9>
- [4] Bozkurt F, Köse C, Sarı A. An inverse approach for automatic segmentation of carotid and vertebral arteries in CTA. Expert Syst Appl . 2018;93(Supplement C):358-75. <https://doi.org/10.1016/j.eswa.2017.10.041>
- [5] Ghasemi J, Ghaderi R, Karami Mollaei MR, Hojjatoleslami SA. A novel fuzzy Dempster-Shafer inference system for brain MRI segmentation. Inf Sci (Ny) . 2013;223:205-20. <http://dx.doi.org/10.1016/j.ins.2012.08.026>
- [6] Patel A, van Ginneken B, Meijer FJA, van Dijk EJ, Prokop M, Manniesing R. Robust cranial cavity segmentation in CT and CT perfusion images of trauma and suspected stroke patients. Med Image Anal . 2017;36:216-28. <https://doi.org/10.1016/j.media.2016.12.002>
- [7] Lauric A, Frisken S. Soft Segmentation of CT Brain Data . Medford MA; 2007. <https://pdfs.semanticscholar.org/62db/1411d22ed24c-6c1c6a8bb1c61f9251b8f72b.pdf>
- [8] Kondo M, Yamashita K, Yoshiura T, Hiwatash A, Shirasaka T, Arimura H, et al. Histogram analysis with automated extraction of brain-tissue region from whole-brain CT images. Springerplus . 2015;4:788. <https://doi.org/10.1186/s40064-015-1587-1>
- [9] Aguilar C, Edholm K, Simmons A, Cavallin L, Muller S, Skoog I, et al. Automated CT-based segmentation and quantification of total intracranial volume. Eur Radiol . 2015;25(11):3151-60. <https://doi.org/10.1007/s00330-015-3747-7>
- [10] Cherukuri V, Ssenyonga P, Warf BC, Kulkarni A V, Monga V, Schiff SJ. Learning based image segmentation of post-operative CT-images: A hydrocephalus case study. In: 2017 8th International IEEE/EMBS Conference on Neural Engineering (NER) . 2017. p. 13-6. <https://doi.org/10.1109/NER.2017.8008280>
- [11] Berndt B, Landry G, Schwarz F. Application of single- and dual-energy CT brain tissue segmentation to PET monitoring of proton therapy Application of single- and dual-energy CT brain tissue segmentation to PET monitoring of proton therapy. Phys Med Biol . 2017;62(6):2427-48. <https://doi.org/10.1088/1361-6560/aa5f9f>
- [12] Zadeh LA. Fuzzy logic – a personal perspective. 2015;281:4-20. <https://doi.org/10.1016/j.fss.2015.05.009>
- [13] Azueto-Ríos Á, Santiago-Godoy R, Hernández-Gómez LE, Hernández-Santiago KA. Implementación de un sistema de imagenología infrarroja para la detección vascular del antebrazo y mano. Rev Mex Ing Biomédica; Vol 38 Núm 2 Mayo - AgostoDO - 1017488/RMIB3824 . 2017 May 14; <https://doi.org/10.17488/RMIB.38.2.4>
- [14] Kamran S, Akhtar N, Alboudi A, Kamran K, Ahmad A, Inshasi J, et al. Prediction of infarction volume and infarction growth rate in acute ischemic stroke. Sci Rep . 2017;7(1). <https://doi.org/10.1038/s41598-017-08044-4>
- [15] Guha I, Das N, Rakshit P, Nasipuri M, Saha PK, Basu S. Design of cerebrovascular phantoms using fuzzy distance transform-based geodesic paths. Adv Intell Syst Comput . 2018;518:359-67. https://doi.org/10.1007/978-981-10-3373-5_36
- [16] Jayalakshmi C, Sathiyasekar K. Analysis of Brain Tumor Using Intelligent Techniques. In: International Conference on Advanced Communication Control and Computing Technologies . Ramanathapuram India; 2016. p. 48-52. <https://doi.org/10.1109/ICACCT.2016.7831598>
- [17] Kar S, Majumder DD. A mathematical theory of shape and neuro-fuzzy methodology-based diagnostic analysis: a comparative study on early detection and treatment planning of brain cancer. Int J Clin Oncol . 2017;22(4):667-81. <https://doi.org/10.1007/s10147-017-1110-5>
- [18] Vishnuvarthanan A, Rajasekaran MP, Govindaraj V, Zhang Y, Thiagarajan A. Development of a combinational framework to concurrently perform tissue segmentation and tumor identification in T1 - W, T2 - W, FLAIR and MPR type magnetic resonance brain images. Expert Syst Appl . 2018;95:280-311. <https://doi.org/10.1016/j.eswa.2017.11.040>
- [19] Boas FE, Fleischmann D. CT artifacts: causes and reduction techniques. Imaging Med . 2012;4(2):229-40. <https://doi.org/10.2217/iim.12.13>
- [20] Gordillo N, Montseny E, Sobrevilla P. State of the art survey on MRI brain tumor segmentation. Magn Reson Imaging . 2013;31(8):1426-38. <http://dx.doi.org/10.1016/j.mri.2013.05.002>
- [21] Davis A, Gordillo N. Fast algorithms for the automatic skull stripping and mid-sagittal plane extraction in neurologic CT images. Memorias del Congr Nac Ing Biomédica. 2014;168-71.
- [22] Gordillo N, Montseny E, Sobrevilla P. A new fuzzy approach to brain tumor segmentation. In: International Conference on Fuzzy Systems . Barcelona, Spain; 2010. p. 1-8. <https://doi.org/10.1109/FUZZY.2010.5584178>