



Multi-vessel coronary thrombosis and interventricular septal rupture post myocardial infarction with ST elevation, unusual presentation

Trombosis coronaria multivaso y ruptura septal interventricular postinfarto de miocardio con elevación del ST, presentación inusual

Oswaldo Aldana Varela,* Verónica Giuliana Chacón Juárez,* Carlos Manríquez Trasviña,* Marco Antonio Hernández Mercado,‡ José León Victoria Campos,§ Norma Eloisa Morales Bernal¶

Keywords:

Coronary thrombosis, multivessel coronary disease, interventricular septal rupture, acute myocardial infarction, coronary angiography.

Palabras clave:

Trombosis coronaria, enfermedad coronaria multivaso, ruptura septal interventricular, infarto agudo de miocardio, angiografía coronaria.

ABSTRACT

Multivessel thrombosis is an uncommon finding in coronary angiography. Ventricular septal rupture is a mechanical complication with high mortality rate in acute myocardial infarction, requiring an invasive emergency treatment. The association of these entities has not been reported in the medical literature. This paper presents the case report of a patient with acute myocardial infarction, that underwent thrombolysis, coronary angiography, percutaneous coronary intervention and emergency surgery due to simultaneous coronary thrombosis of anterior descending artery and right coronary artery with interventricular rupture, refractory cardiogenic shock and death.

RESUMEN

La trombosis multivaso es un hallazgo poco común en la angiografía coronaria. La ruptura septal ventricular es una complicación mecánica con alta mortalidad en el infarto agudo de miocardio, siendo necesario un tratamiento invasivo de emergencia. La asociación de estas entidades no ha sido reportada en la literatura médica. Este artículo presenta el caso clínico de un paciente con infarto agudo de miocardio sometido a trombólisis, coronariografía, intervención coronaria percutánea y cirugía de urgencia por trombosis coronaria simultánea de descendente anterior y coronaria derecha con rotura interventricular, choque cardiogénico refractario y muerte.

INTRODUCTION

ST-elevation myocardial infarction is one of the leading causes of death worldwide, caused by the thrombotic occlusion of a coronary artery, called «culprit artery».¹

Myocardial infarction involving two or more culprit arteries is uncommon in patients undergoing primary percutaneous coronary intervention, and is associated with high mortality.² This entity is difficult to diagnose from 12-leads electrocardiography, it has been postulated that the presence of a diffuse inflammatory process, caused by occlusion of the first artery, brings about

thrombosis of the others.^{3,4} Not practice guidelines are available for the treatment of this complication.

On the other hand, postinfarction ventricular septal rupture (PIVSR) is a mechanical complication that usually appears in the first 24 hours or three to seven days after infarction,^{5,6} with an incidence of 0.17-0.31%⁶ and a near mortality of 100% without surgery or transcatheter closure device.

The association of these pathologies is not mentioned in large retrospective studies.^{2,3,5,7-10} This paper presents a clinical case report of a patient with multivessel coronary thrombosis in hospital, complicated by inter-

* Resident Doctor of the Cardiology and Cardiovascular Surgery Service of the Toluca Medical Center, ISSEMyM, «Lic. Arturo Montiel Rojas». State of Mexico, Mexico.

‡ Investigator and Clinical Advisor. Head of the Cardiology and Cardiovascular Surgery Service of the Toluca Medical Center, ISSEMYM, «Lic. Arturo Montiel Rojas». State of Mexico, Mexico.

§ Interventional Cardiologist. Professor

How to cite: Aldana VO, Chacón JVG, Manríquez TC, Hernández MMA, Victoria CJL, Morales BNE. Multi-vessel coronary thrombosis and interventricular septal rupture post myocardial infarction with ST elevation, unusual presentation. *Cardiovasc Metab Sci*. 2021; 32 (1): 32-37. <https://dx.doi.org/10.35366/98228>

of the High Specialty in Interventional Cardiology of the Toluca Medical Center, ISSEMyM, «Lic. Arturo Montiel Rojas». State of Mexico, Mexico.
 † Researcher and Methodological Advisor. Researcher and Data Manager ConsulMed, México. State of Mexico, Mexico.

Received:
05/08/2020
Accepted:
05/01/2021

ventricular septal rupture after a successful percutaneous intervention.

CASE REPORT

A 50 year old male, smoker during 35 years (8.75 pack-years), with negative past medical history, presented to the emergency department of a secondary care hospital 3 hours after sudden chest pain grade 8/10, accompanied by cough, nausea and vomiting. He was in Killip class II, electrocardiogram showed anterior ST-segment elevation (*Figure 1*), biomarkers: creatine kinase -MB 639.9 mg/dL (0-24 mg/dL), total creatine kinase 5,019 mg/dL and iTn 8.59 ng/mL (0-0.40 ng/mL). Anterior ST-elevation myocardial infarction was diagnosed, thrombolysis was performed using alteplase with door-to-needle time of 15 minutes, decreasing the ST 50%, but due to hemodynamic instabil-

ity and persistent angina he was transferred to tertiary care hospital.

On arrival vital signs: BP 80/50 mmHg, SaO₂ 78%, T 37 °C, HR 113 bpm, RR 34 rpm. Jugular venous distention was recognized. Cardiac auscultation revealed rhythmic heart sounds, no murmurs. Lungs revealed crackling rales. No limb edema. He was intubated and vasopressors/inotropic infusion were set. Electrocardiogram showed J point elevation in DII, DIII, AVF and V1-V5 with anterior leads T wave inversion (*Figure 2*). Chest X-ray revealed cephalization of the pulmonary vessels, Kerley B lines, peribronchial cuffing, «bat wing» pattern, patchy shadowing with air bronchograms, and increased cardiac size (*Figure 3*). Coronary angiography demonstrated thrombotic occlusion of the left anterior descending and thrombotic subocclusive lesion of the right coronary artery. The patient underwent percutaneous coronary

Figure 1:

Initial electrocardiogram:
ST segment elevation in
V2-V5 precordial leads.

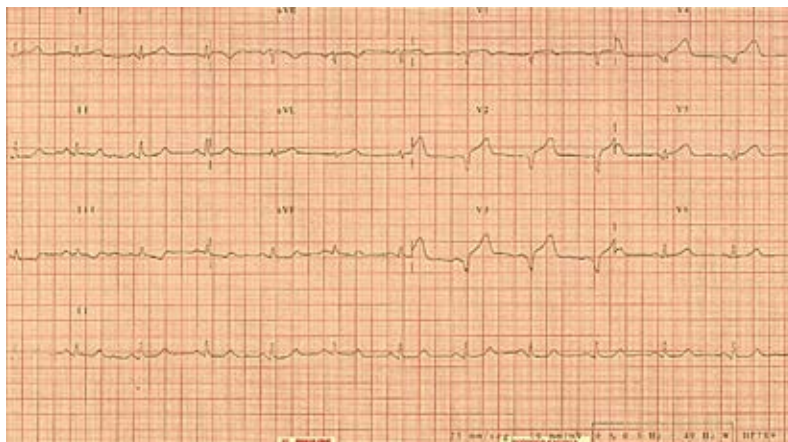

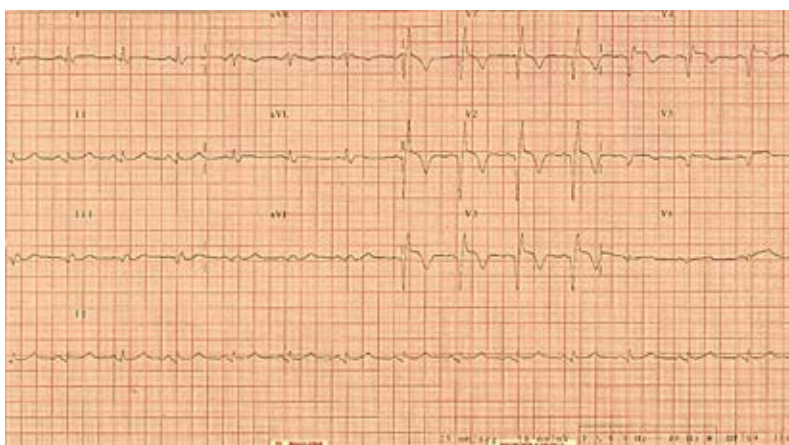

Figure 2:

Electrocardiogram with
inverted T waves from V1
to V4 and biphasic in V5.



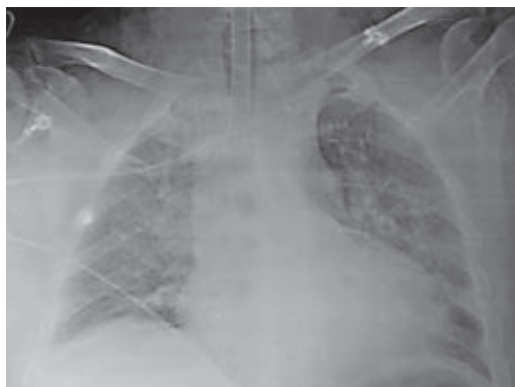

Figure 3: Chest radiograph consistent with pulmonary edema.

intervention of the left anterior descending with four drug-eluting stents and two drug-eluting stents in the right coronary artery, antegrade flow was restored to TIMI 3 (Figure 4).

Ten hours later, he had holosystolic murmur grade III/VI without thrill at the left inferior parasternal border. The echocardiogram showed an interventricular septal rupture of 5×3 mm at the apical level with speed of 4.4 m/s, maximum gradient 77.6 mmHg, QP/QS 1.4, pulmonary artery systolic pressure 43 mmHg, anterior, inferior and septal wall akinesia, apex dyskinesia, without pericardial effusion, intracavitary thrombus or vegetation (Figure 5). Intra-aortic balloon counterpulsation was placed due to cardiogenic shock and, 48 hours later, the septal rupture was repaired with a bovine pericardial patch (Figure 6). Post-surgical echocardiogram revealed a residual defect 3 mm in size, with a speed of 2 m/sec. He died

from refractory cardiogenic shock, before percutaneous closure with transcatheter device.

DISCUSSION

In percutaneous coronary intervention (PCI) for acute ST-segment elevation myocardial infarction (STEMI), the main finding is thrombotic occlusion of a coronary artery, due to rupture or erosion of atherosclerotic plaque,¹ known as the «culprit artery». Simultaneous thrombosis of two main coronary arteries is uncommon.^{2,3} It is defined as STEMI associated with angiographic visualization of two or more thrombi that cause partial or complete occlusion of at least two epicardial coronary arteries.³ The incidence is 2.5% in PCI and 50% in autopsies of patients with sudden cardiac death,¹¹ with hospital mortality of 2 to 5%.^{2,3} Risk factors include: male sex, smoking and systemic arterial hypertension, with an average age of presentation of 59 years. Cardiogenic shock is the clinical presentation in 40% of cases and up to 38% requires an intra-aortic balloon pump (IABP).³

Diagnostic approach includes the search for thrombosis causes (hypercoagulable states,¹² unusual coronary anatomy,¹³ drug-induced coronary vasospasm,¹⁴ endocarditis of the mitral or aortic valve), when they are not identified, it has been postulated that the diffuse inflammatory process of an occluded artery leads to the thrombosis of another;^{3,4} also, multiple plaque rupture secondary to coronary panarteritis,^{15,16} as well as an increase in catecholamines with platelet activation are other proposed theories.¹⁷

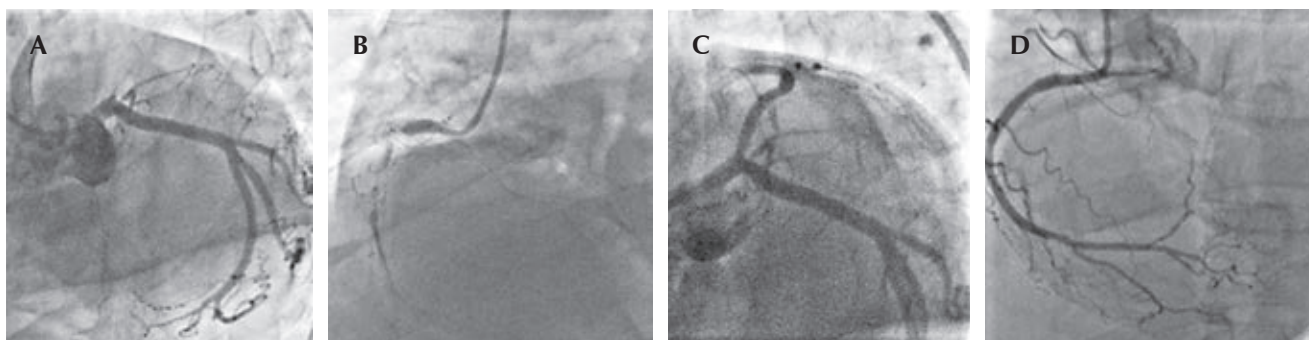

Figure 4: Coronary angiography: **A)** acute occlusion in the left anterior descending artery and **B)** in the right coronary artery. **C)** TIMI III flow return from the left anterior descending artery and **D)** from the right coronary artery.

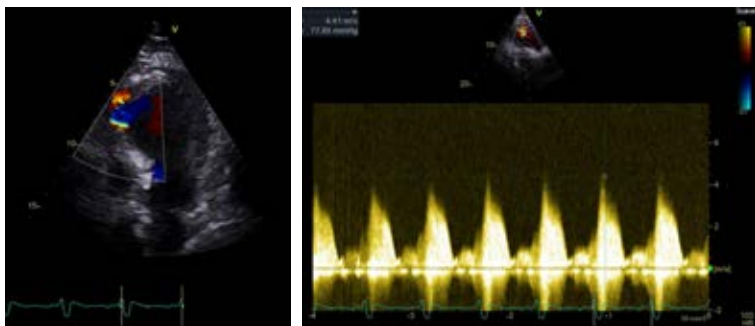

Figure 5: Echocardiogram shows a defect of the interventricular septum at the apical level with a speed of 4.4 m/s and a maximum gradient of 77.6 mmHg.

By electrocardiogram, acute multi-vessel involvement cannot be determined; this patient had ST elevation in anterior leads, but in retrospective studies 29% had elevation in inferior leads, 21% in anterior leads, and 41% in two territories (inferior plus anterior leads),³ so the standard diagnosis is ICP. Coronary angiography of the patient showed occlusion of the right coronary artery plus the anterior descending one; 50% of the cases have this combination.³ He was treated with a direct stent, but thrombus aspiration and the implantation of 2 V-stents are also options with good results.¹⁸

On the other hand, post infarction interventricular septal rupture (PIVSR) is a mechanical complication that causes pulmonary overcirculation and biventricular failure,⁶ it can occur within 24 h to several days after myocardial infarction,⁵ the incidence is 0, 17-0, 31% in STEMI, 49.7% due to inferior infarction and 41.1% anterior infarction,^{5,7,19} without having reported patients with multivessel thrombosis who developed it. The diagnostic standard is transthoracic Doppler echocardiography, with a sensitivity and specificity of 100%, but it can underestimate the size of the rupture, since many are complex (thin, akinetic, greater in systole or diastole).²⁰ Cardiac magnetic resonance imaging provides transverse plane imaging to estimate the size of the defect;²¹ in this patient, it was not performed due to hemodynamic instability.

Early surgical closure is the standard of care despite the high mortality ($56 \pm 23\%$) and postoperative residual shunts (up to 20%),²⁰ in part due to the high hemodynamic instability

of the patients and the friable tissue that surrounds the PIVSR. There is the alternative of delaying surgical closure until the myocardial tissue has healed to better hold the sutures, although it is generally reserved for more stable patients. The interventional approach with a transcatheter occlusion device is considered a definitive treatment, or as a bridge to surgery (hybrid closure) with a 90% success rate in delivery, but the frequency of the residual shunt is unknown.^{8,22} One limitation is the anatomical complexity of the rupture, not appropriate if the size is ≥ 15 mm.²²

The treatment of the patient was according to the procedures established in international guidelines; since he did not present improvement with medical treatment, intra-aortic balloon contrapulsation was placed, although the cardiogenic shock for which he was taken to surgery persisted, which did not improve his hemodynamic status in part due to residual shunt that was attributed to the friable tissue around the PIVSR. It was proposed to close with a percutaneous device; however, due to biventricular failure, he suffered a sudden death.

The 2017 European Society of Cardiology guidelines promote early surgery when there is no improvement with pharmacological treatment (vasodilator, diuretic) and the IABP does not stabilize patients; it may be delayed in patients who respond well to aggressive

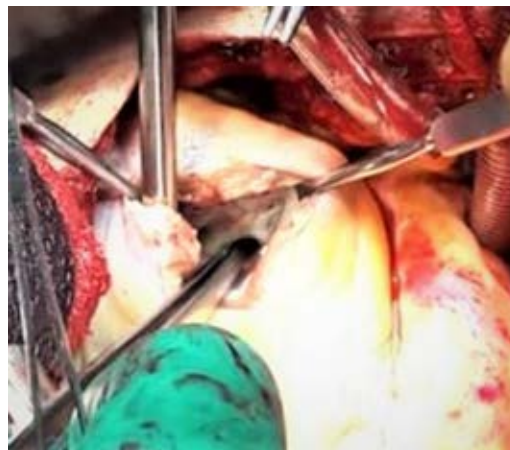

Figure 6: Interventricular septal rupture (surgeon's view).

therapy for heart failure.²³ The same guidelines mention that there is no consensus on the optimal time for surgery. Therefore, to obtain better results, the hemodynamic status of the patient, the anatomical complexity of the defect, and the availability of devices for percutaneous closure as well as a surgical team with experience in these types of complications should be evaluated.

The coexistence of both pathologies has not been reported previously (at least explicitly) in the medical literature. Probably, this association represents a subgroup with extreme mortality, and the lack of autopsy in all cases provides no help to identify them.

CONCLUSIONS

Multivessel coronary thrombosis is an uncommon angiographic finding in an acute myocardial infarction with ST-segment elevation. At this time, not practice guidelines are available for optimal treatment strategy; but restoration of coronary blood flow with thrombolysis or primary PCI, should always be the goal. The presence of PIVSR in this subgroup has not been reported or studied, due to the scarcity of cases; therefore, the gold standard management is not clearly defined, and suitable timing for surgery remains controversial. The present clinical case exposes the medical needs to clarify facts which lead to a reduction of mortality with efficient and scientific supported clinical practice guidelines.

REFERENCES

1. Bentzon JF, Otsuka F, Virani R, Falk E. Mechanisms of plaque formation and rupture. *Circ Res.* 2014; 114 (12): 1852-1866.
2. Pollak PM, Parikh SV, Kizilgul M, Keeley EC. Multiple culprit arteries in patients with ST segment elevation myocardial infarction referred for primary percutaneous coronary intervention. *Am J Cardiol.* 2009; 104 (5): 619-623.
3. Mahmoud A, Saad M, Elgendy IY. Simultaneous multi-vessel coronary thrombosis in patients with ST-elevation myocardial infarction: a systematic review. *Cardiovasc Revasc Med.* 2015; 16 (3): 163-166.
4. Falk E, Shah PK, Fuster V. Coronary plaque disruption. *Circulation.* 1995; 92 (3): 657-671.
5. Crenshaw BS, Granger CB, Birnbaum Y, Pieper KS, Norris DC, Kleiman NS et al. Risk factors, angiographic patterns, and outcomes in patients with ventricular septal defect complicating acute myocardial infarction.

- GUSTO-I (Global Utilization of Streptokinase and TPA for Occluded Coronary Arteries) trial investigators. *Circulation.* 2000; 101 (1): 27-32.
6. Durko AP, Budde RPJ, Geleijnse ML, Kappetein AP. Recognition, assessment and management of the mechanical complications of acute myocardial infarction. *Heart.* 2018; 104 (14): 1216-1223.
7. Arnaoutakis GJ, Zhao Y, George TJ, Sciortino CM, McCarthy PM, Conte JV. Surgical repair of ventricular septal defect after myocardial infarction: outcomes from the Society of Thoracic Surgeons National Database. *Ann Thorac Surg.* 2012; 94 (2): 436-444.
8. Cinq-Mars A, Voisine P, Dagenais F, Charbonneau E, Jacques F, Kalavrouziotis J et al. Risk factors of mortality after surgical correction of ventricular septal defect following myocardial infarction: Retrospective analysis and review of the literature. *Int J Cardiol.* 2016; 206: 27-36.
9. Sakaguchi G, Miyata H, Motomura N, Ueki C, Fukuchi E, Yamamoto H et al. Surgical repair of post-infarction ventricular septal defect-findings from a Japanese national database. *Circ J.* 2019; 83: 2229-2235.
10. Schlotter F, de Waha S, Eitel I, Desch S, Fuernau G, Thiele H. Interventional post-myocardial infarction ventricular septal defect closure: a systematic review of current evidence. *EuroIntervention.* 2016; 12 (1): 94-102.
11. Davies MJ, Thomas A. Thrombosis and acute coronary-artery lesions in sudden cardiac ischemic death. *N Engl J Med.* 1984; 310 (18): 1137-1140.
12. Wang J, Cai X, Cheng X, Song P, Jiang S, Gong J. Acute myocardial infarction caused by tumor-associated thrombotic thrombocytopenic purpura: case report. *Med Princ Pract.* 2014; 23 (3): 289-291.
13. Chen IC, Chao TH, Tsai LM. Simultaneous anterior and inferior wall myocardial infarction in a patient with unusual coronary anatomy. *Acta Cardiol Sin.* 2010; 26: 119-122.
14. Yamazaki K, Funayama N, Okabayashi H, Myojo T, Gima M, Tanaka H et al. Acute coronary syndrome due to coronary thrombus formed by severe coronary spasm: a case report. *J Cardiol.* 2007; 50 (3): 205-212.
15. Goldstein JA, Demetriou D, Grines CL, Pica M, Shoukfeh M, O'Neill WW. Multiple complex coronary plaques in patients with acute myocardial infarction. *N Engl J Med.* 2000; 343 (13): 915-922.
16. Asakura M, Ueda Y, Yamaguchi O, Adachi T, Hirayama A, Hori M et al. Extensive development of vulnerable plaques as a pan-coronary process in patients with myocardial infarction: an angioscopic study. *J Am Coll Cardiol.* 2001; 37 (5): 1284-1288.
17. Fuster V, Lewis A. Conner memorial lecture. mechanisms leading to myocardial infarction: insights from studies of vascular biology. *Circulation.* 1994; 90 (4): 2126-2146.
18. Ginanjar E, Yulianto Y, Salim S, Setyawan W. Double culprits in a patient with ST elevation myocardial infarction: a challenging but rewarding case. *Acta Med Indones.* 2018; 50 (2): 165-167.
19. Singh V, Rodríguez AP, Bhatt P, Alfonso CE, Sakhuja R, Palacios IF et al. Ventricular septal defect complicating ST-elevation myocardial infarctions: a call for action. *Am J Med.* 2017; 130 (7): 863.e1-863.e12.
20. Hamilton MCK, Rodrigues JCL, Martin RP, Manghat NE, Turner MS. The in vivo morphology of post-infarct ven-

- tricular septal defect and the implications for closure. *JACC Cardiovasc Interv.* 2017; 10 (12): 1233-1243.
21. Mubarik A, Iqbal AM. Ventricular septal rupture. In: StatPearls [Internet]. Treasure Island (FL): StatPearls Publishing; 2020. Available in: <https://www.ncbi.nlm.nih.gov/books/NBK534857/#article-31095.s1>
 22. Omar S, Morgan GL, Panchal HB, Thourani V, Rihal C, Patel R et al. Management of post-myocardial infarction ventricular septal defects: a critical assessment. *J Interv Cardiol.* 2018; 31 (6): 939-948.
 23. Ibanez B, James S, Agewall S, Antunes MJ, Bucciarelli-Ducci C, Bueno H et al. ESC Scientific Document Group. 2017 ESC Guidelines for the management of acute myocardial infarction in patients presenting with ST-segment elevation: The Task Force for the management of acute myocardial infarction in patients presenting with ST-segment elevation of the European Society of Cardiology (ESC). *Eur Heart J.* 2018; 39 (2): 119-177.

Correspondence:**Norma Eloisa Morales Bernal**

Researcher and Methodological Advisor.

Researcher and Data Manager

ConsulMed, Mexico. Mexico, Mexico.

Av. Baja Velocidad Km. 57.5,

Carretera México-Toluca Núm. 284,

Col. San Jerónimo Chichahualco, 52170,

Metepec, Estado de México.

E-mail: elisuusmb@hotmail.com